

Original Article

The therapeutic effect of *Centella asiatica* hydroalcoholic extract on gentamicin-induced nephrotoxicity

Leila Hafazeh¹, Saeed Changizi-Ashtiyani^{1*} (D), Farideh Jalali-Mashayekhi², Tina Rahjo¹, Houshang Najafi³, Saeed Babaei⁴

- 1. Traditional and Complementary Medicine Research Center, Arak University of Medical Sciences, Arak, Iran
- 2. Department of Clinical Biochemistry, Arak University of Medical Sciences, Arak, Iran
- 3. Medical Biology Research Center, Kermanshah University of Medical Sciences, Kermanshah, Iran
- 4. Department of Anatomy, School of Medicine, Arak University of Medical Sciences, Arak. Iran

Abstract

Introduction: Antioxidant and anti-inflammatory features of *Centella asiatica* (*Centella*) hydroalcoholic extract is documented in various diseases. This study aimed to investigate the effect of *Centella* hydroalcoholic extract on gentamicin (GM) induced nephrotoxicity.

Methods: In this study, 28 male Wistar rats were studied in 4 groups namely: control, sham, GM+normal saline (NS) and GM+*Centella* extract. In order to nephrotoxicity induction, gentamicin (100mg/kg) was injected as ip for seven days and then *Centella* (100 mg/kg/ip) administered for 7 consecutive days. Finally, the blood samples were collected from heart in order to measure the plasma creatinine (Cr) and urea nitrogen levels. Oxidative stress indices were also measured through assessing the malondialdehyde (MDA) and ferric reduction antioxidant power (FRAP) levels in right kidney. Moreover, histological damages were assessed through studying hematoxylin-eosin stained left kidney sections.

Results: There was a significant increase in Cr, urea nitrogen and MDA levels, as well as renal tissue damages, while FRAP level reduced in the group received GM+NS compared to the sham one. Treatment with *Centella* resulted in a significant decrease in plasma Cr, urea nitrogen, MDA and tissue damages in the GM+*Centella* extract group compared to the GM+NS group. Moreover, FRAP level increased significantly in the GM+*Centella* group compared to the GM+NS group.

Conclusion: Treatment with *Centella* extract is effective for ameliorating the kidney damages in gentamicin-induced nephrotoxicity in rats.

Keywords: Centella asiatica; Gentamicin; Nephrotoxicity; Oxidative stress Received: 20 Feb 2019 Accepted: 18 Jun 2019 *Correspondence to: S. Changizi-Ashtiyani Tel/Fax: +98-8634173526 Email: dr.ashtiyani@arakmu.ac.ir

Introduction

Gentamicin, an aminoglycoside antibiotic, plays a critical and effective role in the treatment of Gram-

negative bacteria; however, it has also been documented to be one of the most leading causes of 20% of renal failures in health care units (Abdelrahman, 2018). The history of kidney disease dates back to thousands of years ago (ChangiziAshtiyani and Cyrus, 2010; Shamsi et al., 2014). The nephrotoxicity mechanism posed by gentamicin is not still fully understood (Ehsani et al., 2017), even though, the reactive oxygen species (ROS) play a vital role in the gentamicin-induced nephrotoxicity mechanism. The production and accumulation of ROS induces apoptosis, tubular necrosis and increases the infiltration of leukocytes (Jaikumkao et al., 2016).

There is a rich literature on the use of medicinal plants and their extracts in the treatment of various diseases, including kidney diseases. The presence of some vital active ingredients such as polyphenols, especially flavonoids and phenolic acids, in medicinal herbs has made them more effective and diverse (Rezaei et al., 2016; Zarei et al., 2014). Flavonoids are one of the main types of polyphenols with numerous medicinal functions; however, their role in kidney diseases has been less concerned. The protective effects of several flavonoids against many nephrotoxic agents, such as gentamicin, alcohol and nicotine has been proved in previous studies (Vargas et al., 2018).

Centella asiatica (Centella) from the Umbelliferae (Apiaceae) family has been used as a medicinal herb in India, China and Sri Lanka throughout the past thousands of years (Chandrika and Kumara, 2015). The primary active constituents in Centella are asiatic acid (AA, a pentacyclic triterpenoid and the main ingredient), madecassoside, madasiatic, fatty acids, amino acids, brahmoside, glycosides isothankuniside and flavonoids. The presence of these compounds causes the plant to have antioxidant and free radicals scavenging properties (Kumari et al., 2016; Ratz-Łyko et al., 2016). The therapeutic effect of Centella has been reported for a variety of diseases (Puttarak et al., 2017; Visweswari et al., 2010). It has been revealed that AA protects individuals against neuronal apoptosis through reducing ROS levels and that it is effective in the treatment of diseases such as Parkinson's and Alzheimer's (Lokanathan et al., 2016). In addition, the protective effect of Centella extract in renal diseases is confirmed in several studies (Maneesai et al., 2017; Yuyun et al., 2018). Yang's et al. (2018) demonstrated the protective effects of AA in Centella on the cisplatin-induced acute renal failure model. Moreover, Kamble and Patin (2018) concluded that the AA has protective effect in doxorubicin toxicity in rats in a dosedependent manner. In a study conducted by Choi after induction of liver damage by et al. dimethylnitrosamine, Centella extract gavage for five days significantly decreased malondialdehyde (MDA) mediators, and and inflammatory increased antioxidant enzymes (Choi et al., 2016). There is, however, a gap in the literature on the effectiveness of the Centella hydroalcoholic extract in gentamicin induced nephrotoxicity model. Hence the present study aimed to evaluate the effect of Centella administration in gentamicin induced nephrotoxicity model.

Materials and methods

Animals and experimental design

The present experimental study was performed on 28 male Wistar rats weighing 180-200g. Throughout the study, the provisions of the Helsinki declaration and all ethics codes on working with laboratory animals approved by Iran's Ministry of Health and Medical Education were fully observed. The protocol was approved by the Ethics Committee under Research No. IR.ARAKMU.REC.1397.97. The rats were purchased from the Animal Breeding Center at Arak University of Medical Sciences, Markazi, Iran. All animals were kept at a 24-22°C and the ambient conditions were 12 hours of brightness/ 12 hours of darkness and free access to standard water and food.

Experimental groups

The animals in this study were assigned into four groups (n =7) as follows: (1) control, no intervention such as injection, surgery or gavage was performed; (2) sham group, the rats received 2ml/day of normal saline (NS) as ip injection during the first and second weeks; (3) gentamycin and normal saline (GM+NS), the rats received 100mg/kg/day of gentamicin (Alborz, Iran) in the first week (Stojiljkovic et al., 2012) and 2ml/day of NS in the second week as ip injection and (4) gentamicin and Centella gentamicin (GM+Centella), the rats received 100mg/kg/day in the first week and 100mg/kg the hydroalcoholic extract of Centella asiatica in the second week as ip injection.

Preparation of Centella asiatica extract

Herbal species were collected from Anzali (Gilan,

Iran) in June and identified by a medicinal plant specialist (voucher No.: Hfbu-2019300). Extraction process was performed using percolation method, as described below. To this end, 500ml of 70% ethanol was added to 100g dry weight of *Centella* leaves and the mixture was stirred at room temperature for 72 hours. The supernatant was then filtered using Whitman Filter No. 1. After the filtration process, the dark green solution in the incubator was evaporated under reduced pressure at 50°C and it was then lyophilized (1mg of dried extract of *Centella* leaves was equivalent to 5.26mg dry leaves) (Binti et al., 2018).

Sample collection method

At the end of the treatment period and after anesthesia, blood samples were taken from the heart for plasma preparation. The plasma creatinine (Cr) and urea nitrogen were measured using an autoanalyzer (Biotjencal, Italy). Furthermore, the rats' kidneys were also removed. The left kidneys were placed in 10% formalin solution for hematoxylin-eosin staining. The right kidneys were transferred to the nitrogen tanks in order to oxidative stress parameters study through measuring malondialdehyde (MDA) and total antioxidant activities of all defense mechanisms, ferric reduction antioxidant power (FRAP) (Moosavi et al., 2011).

Measuring oxidative stress

Renal tissue was homogenized in PBS and 200µl of the homogenized solution was added to a tube containing 20% acetic acid, 0.8% thiobarbituric acid and 8.1% sodium dodecyl sulfate and then the solution was heated in water bath (DUBNOFF, USA) at 95°C for 60min. After cooling down and adding 4ml n-butanol, the samples were centrifuged (4000rpm). The light absorption of the supernatant layer was measured at 532nm wavelength using а spectrophotometer (Spectrolab 7500 UV, UK). Tetraethoxypropane was used as an external standard (Azarkish et al., 2017).

To measure the FRAP, the solution was first prepared using a mixture of 300mmol/l acetate buffer (pH=3.6) and 10mM TPTZ (Merck, Germany) in chloridric acid (40mmol/l) and ferric chloride solution (2mmol/l). Then 1.5ml of the solution was poured into the test tube at 37°C and 50µl from the homogenized sample was added to the above solution in order to

initiate the reaction. Light absorption variations were measured at a wavelength of 593nm. A standard curve was plotted using $FeSO_4$ 7H₂O. FRAP values are reported in μ mol/l (Qasem et al., 2018).

Histological study method

To investigate tissue damages in kidneys, the cortex, external and internal medulla were studied using optical microscopy. Bowman's space enlargement, cell necrosis, vascular congestion and intratubular proteinaceous cast formation were evaluated and graded. In this study, the increased size of Bowman space in gentamicin group rats compared to the sham group, was considered as one hundred percent damage and the percentage of dilation was calculated in other rats to be compared. The cell necrosis, vascular congestion and intratubular cast formation in ten microscopic fields were calculated according to the previous studies (Najafi et al., 2015). These percentages were calculated and the following grades were employed: grade 0 for no damage, grade 1 for 1-20% damage, grade 2 for 21-40% damage, grade 3 for 41-60% damage, grade 4 for 61-80% damage and grade 5 for 81-100% damage. Then the degree of total histopathologic damages, which was equal to the sum of all degrees of damages, was calculated and statistical analysis was performed to examine the total degree of damage.

Statistical analysis

Data were analyzed using SPSS software version 18. One-way ANOVA and Duncan's post hoc tests were used to show the significance of the data. The exact *P*-value was determined using the LSD test. Nonparametric data analysis was also performed using *Kruskal–Wallis* and Mann-Whitney tests. Data were reported as mean±SEM and *P*<0.05 was set as the level of significance.

Results

Centella asiatica treatment improves kidney function

Table 1 shows a significant increase (P<0.001) in the plasma Cr and urea nitrogen parameters (21% and 38%, respectively) in the gentamicin group in comparison to the sham group. Treatment with *Centella* extract resulted in a significant decrease in

Table 1: Serum creatinine and urea-nitrogen concentration in rats with gentamicin (GM) induced nephrotoxicity and received *Centella asiatica* (100mg/kg) for 7 days (GM+*Centella*), GM+normal saline (NS), sham or control groups. $^{***}P$ <0.001 in comparison to sham group; ^{+++}P <0.001 in comparison to GM group.

Parameter	Control	Sham	GM+NS	GM+ <i>Centella</i>
Plasma creatinine, (mg/dl)	0.52 ± 0. 0 14	0.56 ±0.02	0.71 ± 0.02	0.54 ± 0.03 †††
Plasma urea nitrogen (mg/dl)	23.6 ± 1.65	25.4 ± 0.071	41.3 ± 2.86	30.5 ± 2.15 †††

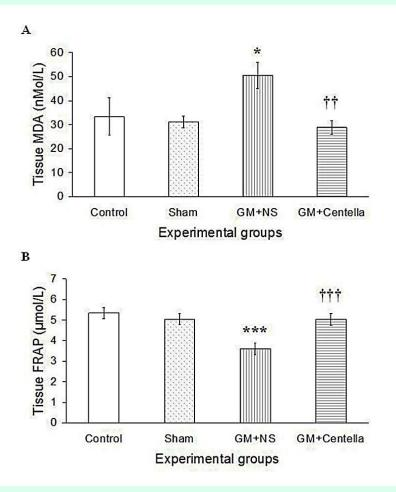

Fig.1. Effects of *Centella asiatica* on (A) renal tissue malondialdehyde (MDA) and (B) ferric reducing/antioxidant power (FRAP) following gentamicin-induced nephrotoxicity in rats with gentamicin (GM) induced nephrotoxicity and received *Centella asiatica* (100mg/kg) for 7 days (GM+*Centella*), GM+normal saline (NS), sham or control groups. P<0.05 and P<0.001 in comparison to sham group; P<0.01 and P<0.001 in comparison to GM group.

Cr and urea nitrogen concentrations, compared to the gentamicin group (*P*<0.001).

Centella asiatica treatment improves oxidative stress

The MDA level in the gentamicin group was 33% higher than that in the sham group (P<0.05) and the FRAP was 28% lower in comparison to the sham group (P<0.001). Moreover, the results revealed a significant decrease (P<0.01) in MDA (52%) and a

significant increase (P<0.001) in FRAP (28%) for the *Centella* group, compared to the gentamicin group (Fig. 1).

Centella asiatica treatment reduces tissue damage

As shown in Table 2, gentamicin injection throughout seven consecutive days in the rats caused obvious tissue damage in the renal cortex and medulla, compared to the sham group. So that the size of

Histopathologic damages		Experimental groups				
		Control	Sham	GM+NS	GM + Centella	
Cortex	Bowman space enlargement	0	0	2.81	3.21	
	Proximal tubal damage	0	0	1.96	1.28	
	The thick ascending limb (TAL) of Henle's loop	0	0	1.34	1.08	
Outer medulla	Pars Recta damage	0	0	1.72	0.82	
	The thick ascending limb (TAL) of Henle's loop	0	0	1.31	1.11	
	Vascular congestion	0	0	1.16	0.87	
	Intra tubular proteinaceous casts	0	0	2.57	2.20	
Inner medulla	Vascular congestion	0	0	0. 82	0.54	
	Intra tubular proteinaceous casts	0	0	2.52	2.26	
Total histopathologic scores		0	0	16.21 ***	13.67 ***++	

Table 2: Effects of *Centella asiatica* extract on renal histopathologic scores induced by gentamicin.

Scores of histopathologic damages in the rats with no intervention (control), normal saline injection (sham), gentamicin and normal saline injection (GM+NS), or gentamycin and *Centella* extract (GM+*Centella*). P<0.001 in comparison to sham group; P<0.01 in comparison to GM group.

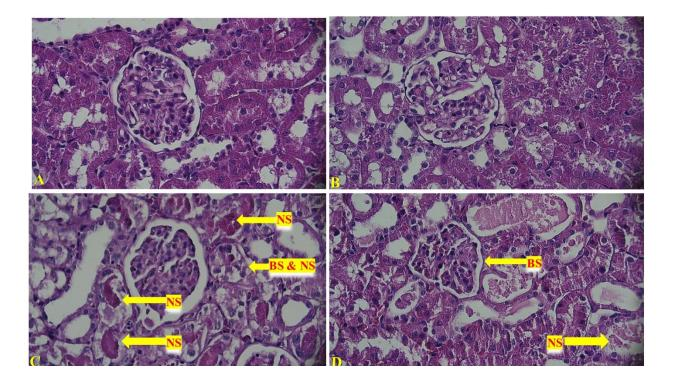

Fig.2. Histopathologic alterations in rat kidneys following gentamicin administration and *Centella asiatica* treatment. Crosssectional view of the kidneys to represents the size of the Bowman's space (BS) and the necrosis of the cell (NS) in the studied groups: A) with no intervention (control); B) normal saline (sham); C) gentamicin and normal saline and D) gentamicin and *Centella* extract (400x magnification and hematoxylin-eosin staining). Bowman's space was 2.81, proximal tubular injury with 1.96 degrees and the thick ascending limb damage with grade 1.34 in the renal cortex of the gentamicin group were observed compared to the sham group. In the external medulla of the kidney, gentamicin injections also resulted in damage to the pars recta and thick ascending limb of Henle's loop at 1.72 and 1.32 degrees, respectively. Furthermore, the vascular congestion and the formation of intratubular proteinaceous casts were evident in the gentamicin group (Table 2 and Fig. 2).

Treatment with *Centella* extract for seven days decreased renal tissue damages in comparison to gentamicin group. So that the injuries in proximal tubule and the thick ascending limb decreased by 1.68 and 1.78, respectively; however, there was no decrease in the Bowman's space. Other tissue injuries, including vascular congestion and intra-tubular protein cast, were decreased in the group treated with *Centella*. In general, *Centella* extract significantly decreased the histopathologic damages (P<0.01) compared to the gentamicin group. Nevertheless, the histopathologic damage was still significantly higher in the treated group than in the sham group (Table 2 and Fig. 2).

Discussion

In the present study, the treatment effect of Centella extract on gentamicin-induced nephrotoxicity model was examined. The results of this study showed that treatment with Centella leads to a decrease in plasma Cr and urea nitrogen, tissue MDA, as well as tissue damages, and increases the antioxidant capacity of the tissue (FRAP). The nephrotoxicity of gentamicin in proximal tubules is due to the destruction of lysosomes, which further results in the release of hydrolysis enzymes and consequently cell necrosis and proximal tubular obstruction (Miller et al., 2018). It was also revealed that the inhibition of membrane proteins, including Na⁺/K⁺-ATPase, also leads to cell death processes (Mingeot-Leclercq and Tulkens, 1999). Disruption of the membrane structures by gentamicin through the release of contractile hormones and platelet aggregation factors, which leads to blockage of the nephrons, changes glomerular permeability and decreases glomerular filtration (Miller et al., 2018; Valipour et al., 2016). In addition, gentamicin is actively reabsorbed in the

proximal tubule and its concentration in tubular cells and its distribution in the circulation lead to a decrease in *creatinine clearance* (C_{Cr}) and an increase in plasma Cr and urea nitrogen (Jafarey et al., 2014). The fact is that serum creatinine still is an acceptable indicator to evaluate *glomerular filtration rate* (*GFR*) and has been the most sensitive serum marker in detecting minor C_{Cr} variations (Dalton, 2010).

In the present study, the gentamicin administration resulted in an increase in plasma Cr and urea nitrogen, compared to the sham group. This increase is probably due to a decrease in the GFR, thereby reducing absorption in the proximal tubule and activating the tubular-glomerular feedback. Aldahmash's et al. study on a 7-day gentamicin injection showed a significant damage to the kidney caused by increased blood urea nitrogen (BUN), eliminated glomerular polarity, reduced brush border and leukocyte infiltration (Aldahmash et al., 2016). In the present study, following the treatment with Centella, plasma Cr and urea nitrogen significantly decreased in the treatment group compared to the gentamicin group. Wang et al. (2013) documented the Centella's recovery effect on renal function. After inducing renal failure with intravenous adriamycin, they injected three different doses of AA and improved renal function by decreasing BUN, Cr and tissue inflammation through enhancing the expression of synaptopodin, nephrin, and podocin.

Other pathways involved in gentamicin nephrotoxicity are increased endothelin, monocyte-macrophage infiltration, production of ROS or oxidative stress and reduction of antioxidant defense systems (Jafarey et al., 2014; Oliveira et al., 2017). Oxidative stress occurs due to the imbalance in pro-oxidants and antioxidants performances and such an imbalance results in the formation of ROS such as anion superoxide, hydrogen peroxide and radical hydroxyl (Moosavi et al., 2011). ROS-induced damage plays an important role in nephrotoxicity pathophysiology and damages the tubular cells through the oxidation of proteins and lipids, thereby promoting DNA damage and induction of apoptosis (Oliveira et al., 2017). MDA is a major product of lipid peroxidation and the administration of gentamicin seems to cause a sharp increase in the MDA level as an oxidative stress marker in tubules and glomeruli (Aldahmash et al., 2016). In the present study, following the

administration of gentamicin, the MDA level increased in the gentamicin group, compared to the sham one; however, it significantly decreased after treatment with *Centella*. It has been shown that *Centella* has *free radical scavenging activities* (Arora et al., 2018).

The study of Masola et al. showed antioxidant effects of Centella extract on the diabetic nephropathy model as the MDA increased after streptozotocin-induced diabetic nephropathy, MDA decreased after seven days of treatment with Centella at doses of 500 and 1000mg/kg and the expression of glutathione Stransferase (GST) as an antioxidant also increased. Increased function of the GST leads to the conversion of highly-reactive metabolites towards less toxicity (Masola et al., 2018). In addition, high levels of polyphenols and flavonoids in the herbal extract play the most critical role in antioxidant activities (Lokanathan et al., 2016). In this study, the antioxidant properties of Centella were also evaluated using FRAP parameter. The FRAP decreased in the gentamicin group and treatment with Centella caused a significant increase in FRAP in comparison to the gentamicin group. This finding indirectly indicates an increase in antioxidant capacity of renal tissue by Centella administration.

The results of 30 days of ethanolic extract of Centella gavage on albino albumin-treated with isoniazid showed that the use of 100mg/kg of extract had an effective role in reducing the oxidative stress and improving renal function. Ethanolic extract of Centella has a high antioxidant capacity and can remove free radicals. This might be due to the presence of various antioxidant compounds in the extract. Some researchers believe that increased antioxidants in the extract are the main cause of the decrease in urea and creatinine levels in the groups receiving isoniazid (Ghosh et al., 2017). A similar mechanism was observed in the present study. Studies have noted that AA reduces kidney damage following doxorubicin induced toxicity in vital organs. The tissue is protects by modulation of Nrf2 translocation as this translocation indirectly generates phase II antioxidant enzymes. As an obvious fact, AA has antioxidant and radical scavenge functions (Kamble and Patil, 2018). The results of a study examining the effects of Centella on inflammatory cytokines in the kidney of diabetic rats indicated its modulating effects on inflammatory cytokines through reducing TNF-a and

INF- γ and increasing IL-4 and IL-10. It might be part of the *Centella's* protective mechanism (Masola et al., 2018). Hence the improvement of the observed tissue indices in the *Centella* groups can be attributed to the presence of antioxidants and anti-inflammatory agents in the extract.

In the present study, 7 consecutive days of gentamicin injection resulted in significant tissue damages to the cortex and medulla in the gentamicin group compared to the sham group. The same findings are obtained in other studies (Sayed-Ahmed and Nagi, 2007; Yaman and Balikci, 2010). These damages are probably caused by inflammation, glomerular congestion and tubular fibrosis (Lakshmi and Sudhakar, 2010). On the other hand, Centella treatment significantly reduced tissue damage in the treated group in comparison to the gentamicin group. Centella has the potential to enhance cellular regeneration capacity (Ruszymah et al., 2012). AA has also been documented to reduce the tissue damage caused by lipopolysaccharide in rats since it inhibits Notch signaling (an important pathway in inflammation). Studies have suggested that AA also improves microcirculation and reverses fibrosis in humans with varicose veins. Centella showed positive protective effects on the renal function improvement in the adriamycin-induced nephropathy in rat model (Wang et al., 2013). In addition, Meng et al., with the ligation of the left ureter and the development of renal fibrosis durina seven consecutive days, showed that AA reduced tissue damages by inhibiting the TGF-B/Smad pathway (the pathway leading to renal fibrosis) (Meng et al., 2015; Yuyun et al., 2018). In the present study, Centella might also improve tissue damage through regulating the fore mentioned pathways, a subject to be further studied in the future.

Conclusion

The results of this study showed that treatment with *Centella* hydroalcoholic extract in a gentamicininduced nephrotoxicity model could improve renal function and prevent further damages due to the presence of multiple active substances with antioxidant potential and through free radical scavenging activity and reducing inflammation. Accordingly, the *Centella* extract would be a promising treatment for gentamicin nephrotoxicity.

Acknowledgments

The authors would like to express their gratitude to the Research Council at Arak University of Medical Sciences (Grant Number: 3064) for their financial support.

Conflict of interest

No Conflict of interest is declared.

References

- Abdelrahman R. Protective effect of apocynin against gentamicin-induced nephrotoxicity in rats. Hum Exp Toxicol 2018; 37: 27-37.
- Aldahmash BA, El-Nagar DM, Ibrahim KE. Reno-protective effects of propolis on gentamicin-induced acute renal toxicity in swiss albino mice. Nefrologia 2016; 36: 643-652.
- Arora R, Kumar R, Agarwal A, Reeta KH, Gupta YK. Comparison of three different extracts of Centella asiatica for anti-amnesic, antioxidant and anticholinergic activities: in vitro and in vivo study. Biomed Pharmacother 2018; 105: 1344-1352.
- Changizi-Ashtiyani S, Cyrus A. Rhazes, a genius physician in diagnosis and treatment of kidney calculi in medical history. Iran J Kidney Dis 2010; 4: 106-10.
- Azarkish F, Hashemi K, Talebi A, Kamalinejad M, Soltani N, Pouladian N. Effect of the administration of Solanum nigrum fruit on prevention of diabetic nephropathy in streptozotocin-induced diabetic rats. Pharmacognosy Res 2017; 9: 325-332.
- Binti Mohd Yusuf Yeo NA, Muthuraju S, Wong JH, Mohammed FR, Senik MH, Zhang J, et al. Hippocampal amino-3-hydroxy-5-methyl-4-isoxazolepropionic acid GluA1 (AMPA GluA1) receptor subunit involves in learning and memory improvement following treatment with Centella asiatica extract in adolescent rats. Brain Behav 2018; 8: e01093.
- Chandrika UG, Kumara PA. Gotu Kola (Centella asiatica): Nutritional Properties and Plausible Health Benefits. Adv Food Nutr Res 2015; 76: 125-57.
- Choi MJ, Zheng HM, Kim JM, Lee KW, Park YH, Lee DH. Protective effects of Centella asiatica leaf extract on dimethylnitrosamine-induced liver injury in rats. Mol Med Rep 2016; 14: 4521-4528.
- Dalton RN. Serum creatinine and glomerular filtration rate: perception and reality. Clin Chem 2010; 56: 687-9.
- Ehsani V, Amirteimoury M, Taghipour Z, Shamsizadeh A, Bazmandegan G, Rahnama A, et al. Protective effect of hydroalcoholic extract of Pistacia vera against gentamicin-induced nephrotoxicity in rats. Ren Fail 2017; 39: 519-525.
- Ghosh K, Indra N, Jagadeesan G. The ameliorating effect of Centella asiatica ethanolic extract on albino rats

treated with isoniazid. J Basic Clin Physiol Pharmacol 2017; 28: 67-77.

- Jafarey M, Changizi-Ashtiyani S, Najafi H. Calcium dobesilate for prevention of gentamicin-induced nephrotoxicity in rats. Iran J Kidney Dis 2014; 8: 46-52.
- Jaikumkao K, Pongchaidecha A, Thongnak LO, Wanchai K, Arjinajarn P, Chatsudthipong V, et al. Amelioration of renal inflammation, endoplasmic reticulum stress and apoptosis underlies the protective effect of low dosage of atorvastatin in gentamicin-induced nephrotoxicity. PloS One 2016;11: e0164528.
- Kamble SM, Patil CR. Asiatic acid ameliorates doxorubicininduced cardiac and hepato-renal toxicities with Nrf2 transcriptional factor activation in rats. Cardiovasc Toxicol 2018; 18: 131-141.
- Kumari S, Deori M, Elancheran R, Kotoky J and Devi R. *In vitro* and *in vivo* antioxidant, anti-hyperlipidemic properties and chemical characterization of *centella asiatica* (L.) extract. Front Pharmacol 2016; 7: 400.
- Lakshmi B, Sudhakar M. Protective effect of Zingiber officinale on gentamicin-induced nephrotoxicity in rats. Int J Pharmacol 2010; 6: 58-62.
- Lokanathan Y, Omar N, Ahmad Puzi NN, Saim A, Hj Idrus R. Recent updates in neuroprotective and neuroregenerative potential of Centella asiatica. Malays J Med Sci 2016; 23: 4-14.
- Maneesai P, Bunbupha S, Kukongviriyapan U, Senggunprai L, Kukongviriyapan V, Prachaney P et al. Effect of asiatic acid on the Ang II-AT₁R-NADPH oxidase- NF-κB pathway in renovascular hypertensive rats. Naunyn Schmiedebergs Arch Pharmacol 2017; 390: 1073-1083.
- Masola B, Oguntibeju OO, Oyenihi AB. Centella asiatica ameliorates diabetes-induced stress in rat tissues via influences on antioxidants and inflammatory cytokines. Biomed Pharmacother 2018; 101: 447-457.
- Meng XM, Zhang Y, Huang XR, Ren GL, Li J, Lan HY. Treatment of renal fibrosis by rebalancing TGF-β/Smad signaling with the combination of asiatic acid and naringenin. Oncotarget 2015; 6: 36984-97.
- Miller BLK, Garg P, Bronstein B, LaPointe E, Lin H, Charytan DM, et al. Extracorporeal stromal cell therapy for subjects with dialysis-dependent acute kidney injury. Kidney Int Rep 2018; 3: 1119-1127.
- Mingeot-Leclercq MP, Tulkens PM. Aminoglycosides: nephrotoxicity. Antimicrob Agents Chemother 1999; 43: 1003-12.
- Moosavi SM, Ashtiyani SC, Hosseinkhani S. L-carnitine improves oxidative stress and suppressed energy metabolism but not renal dysfunction following release of acute unilateral ureteral obstruction in rat. Neurourol Urodyn 2011; 30: 480-7.
- Najafi H, Ashtiyani SC, Madani SH, Fakhri SA, Yarijani ZM, Hazem ME. Therapeutic effects of Curcumin on renal tissue damages induced by ischemia reperfusion in rat. Koomesh 2015; 16: 273-81.
- Oliveira CS, Rodrigues AM, Nogueira GB, Nascimento MA, Punaro GR, Higa EM. Moderate aerobic exercise on the recovery phase of gentamicin-induced acute kidney

injury in rats. Life Sci 2017; 169: 37-42.

- Puttarak P, Dilokthornsakul P, Saokaew S, Dhippayom T, Kongkaew C, Sruamsiri R, et al. Effects of Centella asiatica (L.) Urb. on cognitive function and mood related outcomes: a systematic review and meta-analysis. Sci Rep 2017; 7: 10646.
- Qasem MA, Noordin MI, Arya A, Alsalahi A, Jayash SN. Evaluation of the glycemic effect of *Ceratonia siliqua* pods (Carob) on a streptozotocin-nicotinamide induced diabetic rat model. Peer J 2018; 6: e4788.
- Ratz-Łyko A, Arct J, Pytkowska K. Moisturizing, antiinflammatory properties of cosmetic formulations containing Centella asiatica extract. Indian J Pharm Sci 2016; 78: 27-33.
- Rezaei M, Zamani S, Ghasemi A, Rahimi A, Nabi N, Changizi-Ashtiyani S, et al. The effects of Hydroalcoholic extract of melissa officinalis. L on the level of renal function and liver enzymes in diabetic rats. Iran J Endocrinol Metab 2016; 17: 353-61.
- Ruszymah BH, Chowdhury SR, Manan NA, Fong OS, Adenan MI, Saim AB. Aqueous extract of Centella asiatica promotes corneal epithelium wound healing in vitro. J Ethnopharmacol 2012; 140: 333-8.
- Sayed-Ahmed MM, Nagi MN. Thymoquinone supplementation prevents the development of gentamicin-induced acute renal toxicity in rats. Clin Exp Pharmacol Physiol 2007; 34: 399-405.
- Shamsi M, Haghverdi F, Changizi-Ashtiyani S. A brief review of Rhazes, Avicenna, and Jorjani's views on diagnosis of diseases through urine examination. Iran J Kidney Dis 2014; 8: 278-85.
- Stojiljkovic N, Stoiljkovic M, Randjelovic P, Veljkovic S, Mihailovic D. Cytoprotective effect of vitamin C against gentamicin-induced acute kidney injury in rats. Exp

Toxicol Pathol 2012; 64: 69-74.

- Valipour P, Heidarian E, Khoshdel A, Gholami-Arjenaki M. Protective effects of hydroalcoholic extract of ferulago angulata against gentamicin-induced nephrotoxicity in rats. Iran J Kidney Dis 2016; 10: 189-96.
- Vargas F, Romecín P, García-Guillén AI, Wangesteen R, Vargas-Tendero P, Paredes MD, et al. Flavonoids in kidney health and disease. Front Physiol 2018; 9: 394.
- Visweswari G, Prasad KS, Chetan PS, Lokanatha V, Rajendra W. Evaluation of the anticonvulsant effect of Centella asiatica (gotu kola) in pentylenetetrazolinduced seizures with respect to cholinergic neurotransmission. Epilepsy Behav 2010; 17: 332-5.
- Wang Z, Liu J, Sun W. Effects of asiaticoside on levels of podocyte cytoskeletal proteins and renal slit diaphragm proteins in adriamycin-induced rat nephropathy. Life Sci 2013; 93: 352-8.
- Yaman I, Balikci E. Protective effects of nigella sativa against gentamicin-induced nephrotoxicity in rats. Exp Toxicol Pathol 2010; 62: 183-90.
- Yang C, Guo Y, Huang TS, Zhao J, Huang XJ, Tang HX, et al. Asiatic acid protects against cisplatin-induced acute kidney injury via anti-apoptosis and anti-inflammation. Biomed Pharmacother 2018; 107: 1354-1362.
- Yuyun X, Xi C, Qing Y, Lin X, Ke R, Bingwei S. Asiatic acid attenuates lipopolysaccharide-induced injury by suppressing activation of the Notch signaling pathway. Oncotarget 2018; 9: 15036-15046.
- Zarei A, Ashtiyani SC, Vaezi GH. A study on the effects of the hydroalcholic extract of the aerial parts of Alhagi camelorum on prolactin and pituitary-gonadal activity in rats with hypercholesterolemia. Arch Ital Urol Androl 2014; 86: 188-92.